UNITING THE WORLD FOR LITTLE HEARTS
Indian Innovation, Global Collaboration



CASES FOR INTERVENTION WORKSHOP



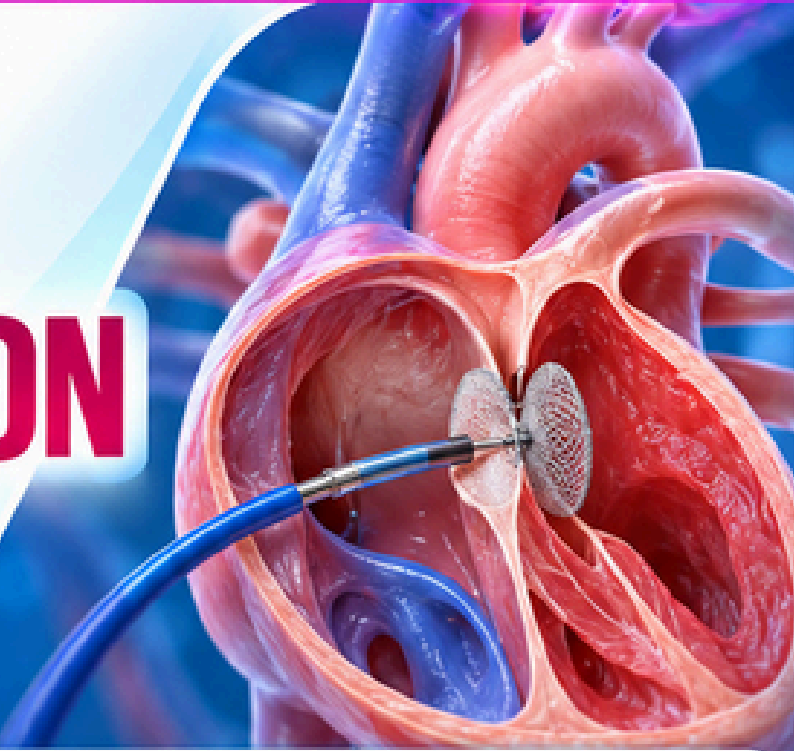

DATE

08 October 2026



TIME

9:00 AM to 6:00 PM



VENUE

STAR Hospital & Rainbow Hospital,
Banjara Hills



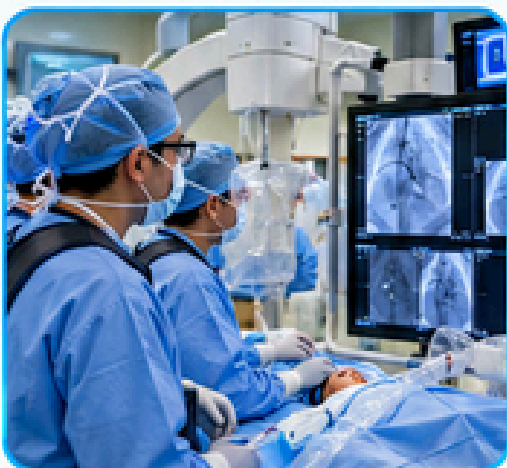

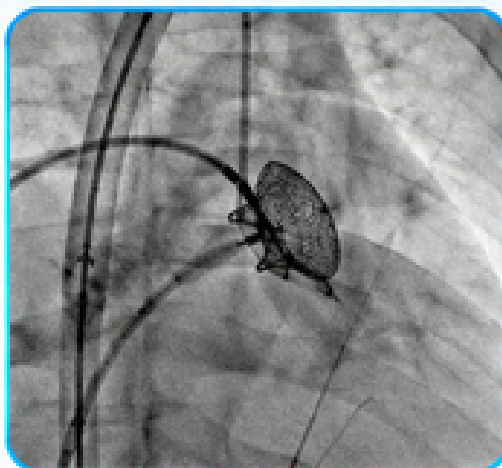

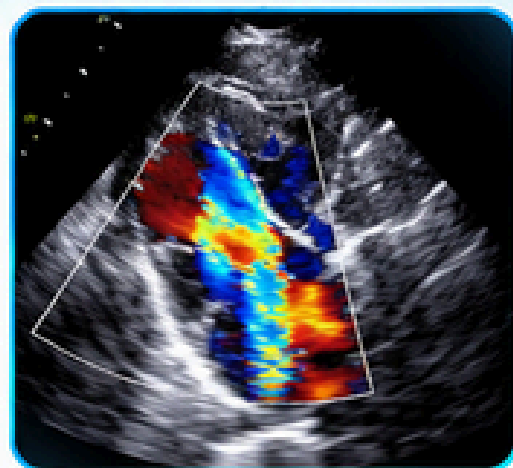

PROGRAMME

COURSE DIRECTOR/MODERATOR:
DR BHARAT DALVI

LIVE CASE OPERATORS : **DR NITHIN RAO AND TEAM / DR K NAGESWARA RAO AND TEAM**

COORDINATOR

DR SUMAN VYAS/ DR RAJESH/ DR SUDEEP VERMA

TIME	VENUE	CASE DETAILS	INTENDED PROCEDURE
9-9:45 AM (Live Case)	STAR	13 years old - Moderate to large PDA with severe COA	Covered stent+ Device closure versus device closure of PDA + balloon dilation
9:45-10 AM (Live in box)	Transcatheter Closure of aorta to LA tunnel - Dr Shatanik Sarkar Transcatheter Fontan case series - Dr Jayita Nandy Das		
10-10:45 AM (Live Case)	Rainbow	15 years old -Large portosystemic shunt	IVC stenting with exclusion of portosystemic shunt
10:45-11 AM (Live in box)	Case of balloon dilatation of 5th arch - Dr Swati Dash Gerbode defect device closure case series - Dr Farheen Qureshi		
11-11:45 AM (Live Case)	STAR	2 years old -Moderate Perimembranous VSD	VSD device closure
11:45-12 PM (Live in box)	Closure of LA to azygous vein communication after Warden repair - Dr Ananya shetty Simultaneous Coarctation dilatation and closure of PDA case series- Dr Ridhi P		
12-12:45 PM (Live Case)	Rainbow	18 months old coronary fistula from RCA to RV inlet	CAVF device closure
12:45-1 PM (Live in box)	Navigating through struts: simultaneous redo coarctation stenting and PDA device closure : Dr Jayita Nandy Das Outlet VSD device closure case series - Dr Shantanu Jain		
1-2 PM	LUNCH		
2-2:45 PM (Live Case)	STAR	59 years old -Sinus venosus ASD with systemic hypertension	SVC Stenting

For any information log onto

www.pcsi2026hyd.com

PROGRAMME

TIME	VENUE	CASE DETAILS	INTENDED PROCEDURE
2:45-3 PM (Live in box)	Case of aortic pseudoaneurysm closure - Dr Sudeep Verma Case of embolisation of implanted pulmonary valve - Dr Amitabh chatopadhyay		
3-3:45 PM (Live Case)	Rainbow	30 years old -Post ICR for TOF with severe PR; OR 30 years old post Rastelli surgery using contegra conduit with severe stenosis / PR	PVR using Harmony 2 valve or Melody valve
3:45-4 PM (Live in box)	Transcatheter rerouting of Scimitar vein - Dr Prashant patil Case of ASD device embolisation- Dr Aneesh Kulkarni		
4-4:45 PM (Live Case)	STAR	50 years old case of SV ASD with Pulmonary hypertension	SVC stenting
4:45-5 PM (Live in box)	Sick sinus syndrome after ASD device closure - Dr Hemanth Nayak Transcatheter closure of coronary AV fistula and pulmonary valve implantation - Dr Alka Madhavankutty		
5-5:45 PM (Live Case)	Rainbow	16 years old -post PBPV for severe pulmonary stenosis - large ASD with RV diastolic dysfunction	ASD device closure
5:45-6:00 PM (Live in box)	Atrial Flow Regulator (AFR) - Dr. Siva Kumar		
6:00 - 6:30 PM (Live Case)	STAR	8 years old - Post ICR and RPA plasty for TOF - bilateral PA stenosis -	Bilateral PA stenting

PROGRAMME

TIME	VENUE	CASE DETAILS	INTENDED PROCEDURE
Additional case	STAR/Rainbow	17 years old - Aortoarteritis -post balloon dilatation with restenosis of aorta	Balloon dilatation/stent placement
Additional case	STAR/Rainbow	5 Years old - Large ASD with additional fenestration in posterior septum	ASD device closure
Additional case	STAR/Rainbow	Large OS ASD	ASD device closure
Additional case	STAR/Rainbow	Post CS TAPVC repair- moderate MalAigned ASD	ASD device closure

PROGRAMME

Live Case Operators	
Dr Felix Berger	Dr Edwin Francis
Dr Worakan Promphan	Dr Susheel Azad
Dr Michael Schmidt	Dr Neeraj Awasthy
Dr Chetan Mehta	Dr Nithin Rao
Dr Shiva Kumar	Dr Suman Vyas
Dr Krishna Kumar	Dr Prashanth Patil
Dr RADHAKrishnan	Dr Shweta Bakhru
Dr Bharat Dalvi	Dr Rajesh Gudipati
Dr Jayaranganath	Dr Bhargavi Dhulipudi
Dr Nageswara Rao	Dr Amol Gupta
Dr Muthukumar	Dr Srujan Reddy
Dr Amitabha Chattopadhyay	Dr Sudeep Verma